





























































- Rendered image can be rotated in the 3 cardinal directions (X, Y and Z axes)
- Light mode and filtering levels change the image to emphasize different structures
 - maximum intensity displays brightest intensity echoes (e.g. skeleton)
 - minimum intensity displays lowest intensity echoes (e.g. fluid filled structure) JOHNS HOPKINS

Gynecology and Obstetrics

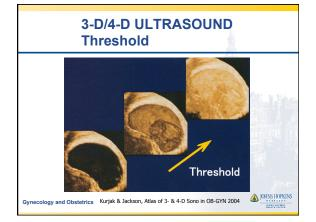

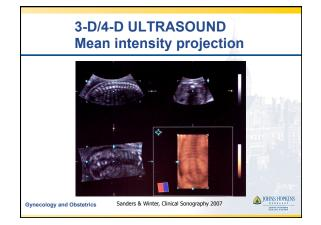

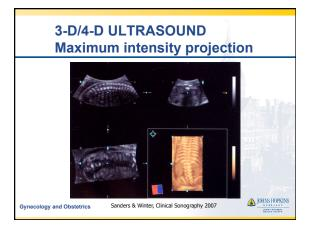

3-D ULTRASOUND Rendering display options

- Inversion mode inverts gray scale of voxels - anechoic structures become echogenic - echogenic structures become anechoic
- · Tomographic imaging multislice display of volume at fixed intervals (similar to CT, MR)
- "Electronic scalpel" (3-D cutting) "cuts" or crops unnecessary part of rendered image JOHNS HOPKINS

Gynecology and Obstetrics

```
3-D ULTRASOUND
            Inversion mode
                             Double Renal
                             Collection System
                                                JOHNS HOPKINS
                   J Ultrasound Med 2005;24:201
ology and Obstetrics
```

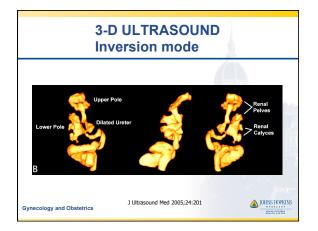

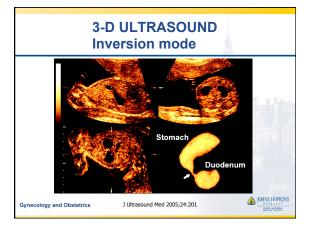

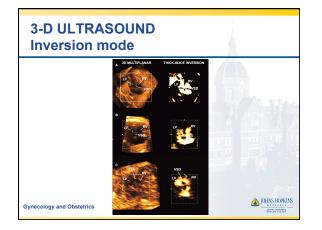

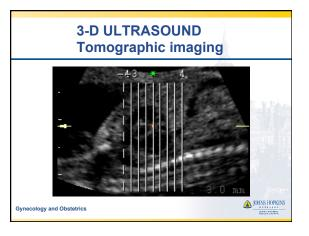

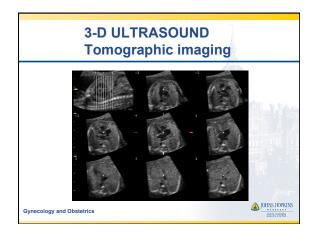

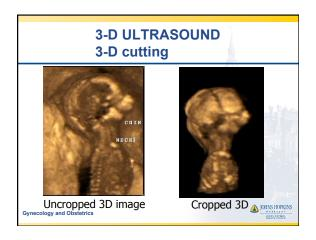

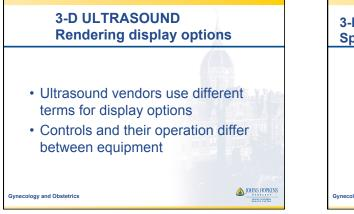

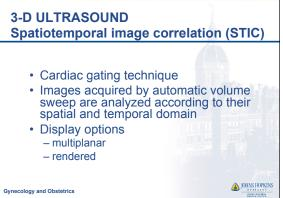

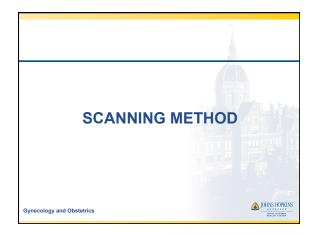

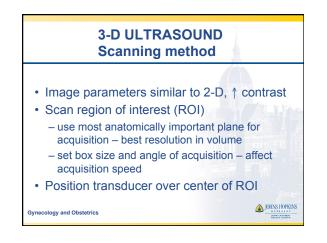

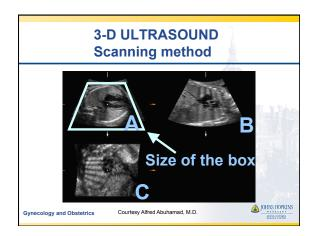

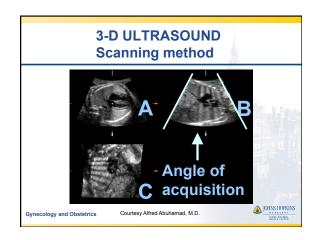

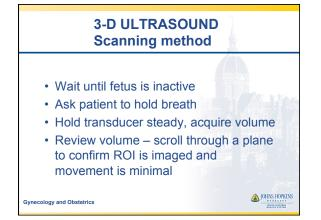

<section-header><section-header>

4-D ULTRASOUND Scanning method

- Image parameters similar to 3-D
 Set up with 2-D localizing image

 identify region of interest
 fluid adjacent to fetus
- Activate 4-D, place rendering line in fluid adjacent to region of interest
- Hold transducer still, allow fetus to move
- Displayed image is 90° to scanning plane
- Volume can be rotated while scanning

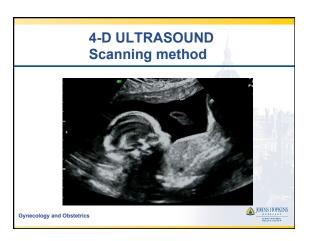



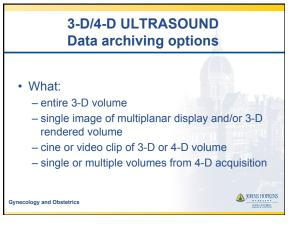

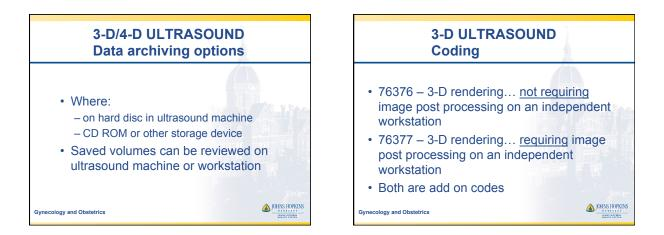



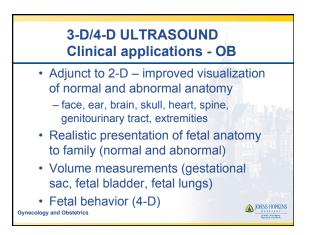

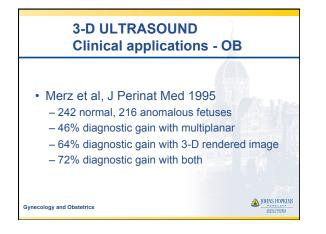

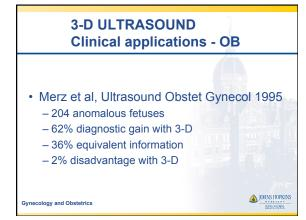

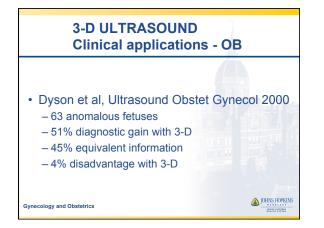

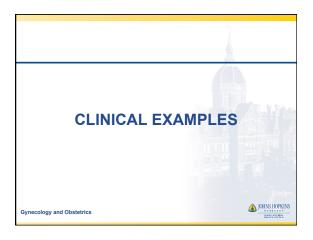

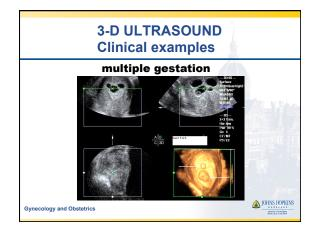

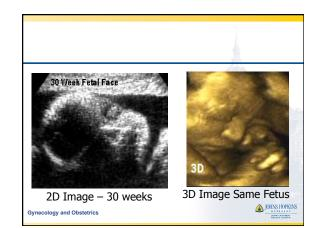

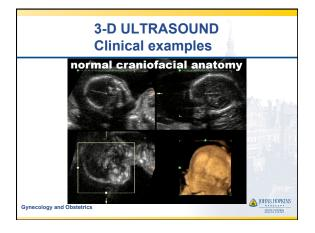

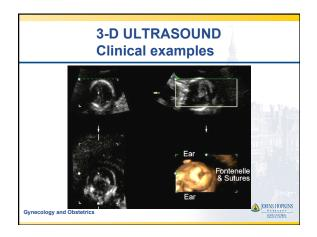

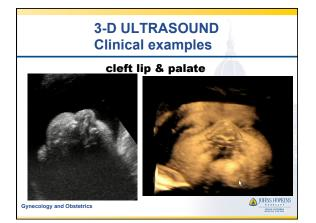

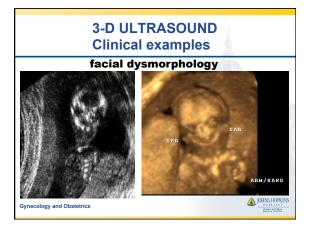

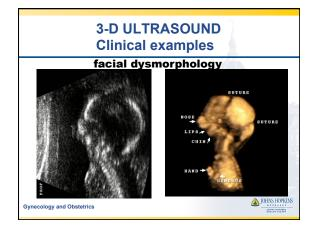

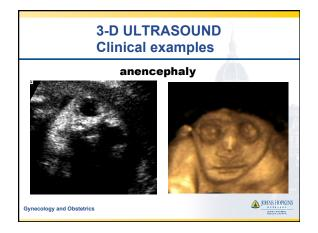

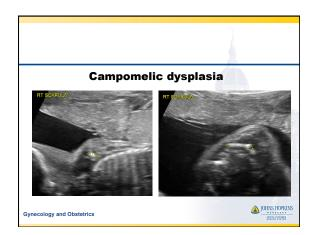

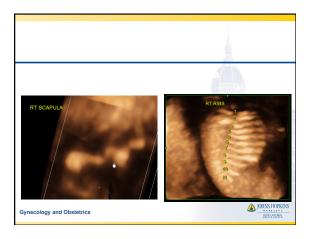



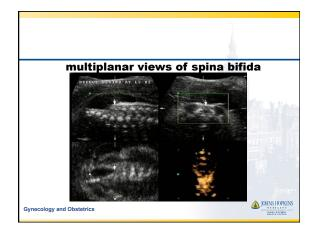

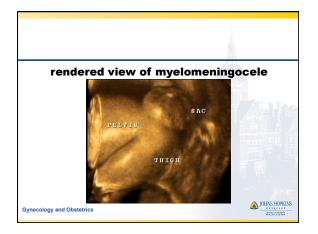

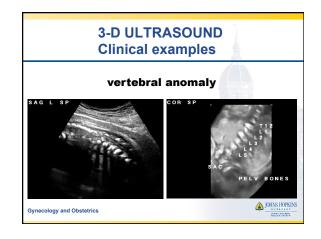

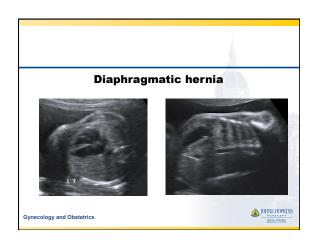

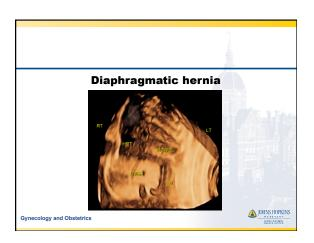

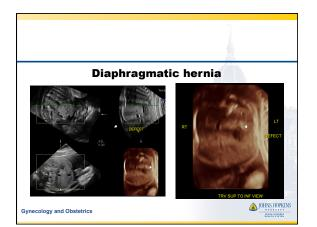

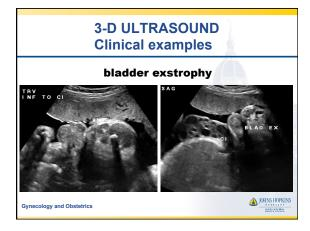

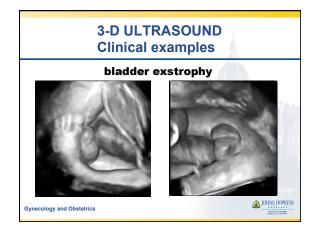

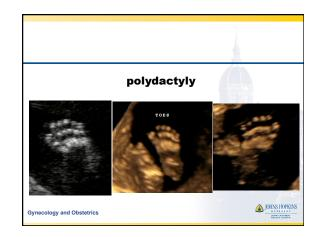



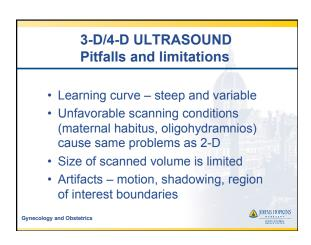

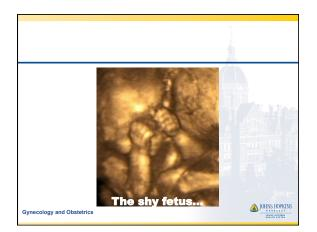

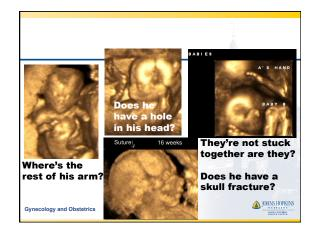



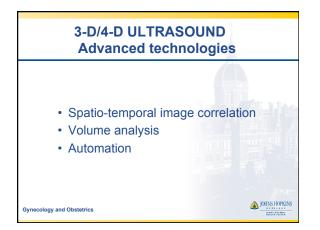

SPATIO-TEMPORAL IMAGE CORRELATION

- 4-D cine sequence of fetal heart cycle
- Data acquired by single, automatic volume sweep
- Data analyzed according to spatial and temporal domain

Gynecology and Obstetrics

JOHNS HOPKINS





























